

UC Irvine

Clinical Practice and Cases in Emergency Medicine

Title

Indicators of Subarachnoid Hemorrhage as a Cause of Sudden Cardiac Arrest

Permalink

<https://escholarship.org/uc/item/2mq297jt>

Journal

Clinical Practice and Cases in Emergency Medicine, 1(2)

Authors

Zachariah, Joseph
Stanich, Jessica A.
Braksick, Sherri A.
et al.

Publication Date

2017

DOI

10.5811/cpcem.2017.1.33061

Copyright Information

Copyright 2017 by the author(s). This work is made available under the terms of a Creative Commons Attribution License, available at <https://creativecommons.org/licenses/by/4.0/>

Peer reviewed

Indicators of Subarachnoid Hemorrhage as a Cause of Sudden Cardiac Arrest

Joseph Zachariah, DO*

Jessica A. Stanich, MD†

Sherri A. Braksick, MD*

Eelco FM. Wijdicks, MD, PhD*

Ronna L. Campbell, MD, PhD†

Malcolm R. Bell, MD‡

Roger White, MD§

*Mayo Clinic, Department of Neurology, Rochester, Minnesota

†Mayo Clinic, Department of Emergency Medicine, Rochester, Minnesota

‡Mayo Clinic, Department of Internal Medicine, Division of Cardiovascular Diseases, Rochester, Minnesota

§Mayo Clinic, Departments of Anesthesiology and Internal Medicine, Division of Cardiovascular Diseases, Rochester, Minnesota

Section Editor: Rick A. McPheeters, DO

Submission history: Submitted November 3, 2016; Revision received December 27, 2016; Accepted January 11, 2017

Electronically published March 16, 2016

Full text available through open access at http://escholarship.org/uc/uciem_cpccm

DOI: 10.5811/cpccm.2017.1.33061

Subarachnoid hemorrhage (SAH) may present with cardiac arrest (SAH-CA). We report a case of SAH-CA to assist providers in distinguishing SAH as an etiology of cardiac arrest despite electrocardiogram findings that may be suggestive of a cardiac etiology. SAH-CA is associated with high rates of return of spontaneous circulation, but overall poor outcome. An initially non-shockable cardiac rhythm and the absence of brain stem reflexes are important clues in identifying SAH-CA. [Clin Pract Cases Emerg Med. 2017;1(2):132–135.]

INTRODUCTION

Subarachnoid hemorrhage (SAH) as a cause of out-of-hospital cardiac arrest (OHCA) is rare.¹⁻³ Most patients will present with pulseless electrical activity or asystole. SAH-CA is not typically due to intrinsic cardiac disease although numerous changes can be seen on electrocardiography.^{4,5} We report a case of SAH-CA to review the pathophysiology and remind clinicians to consider intracranial hemorrhage as a cause of death in any patient presenting with a non-shockable rhythm and lack of brainstem reflexes.

CASE REPORT

A 55-year-old man with no cardiac history collapsed at work. Bystander cardiopulmonary resuscitation (CPR) was initiated promptly, and initial rhythm on emergency medical services (EMS) personnel arrival was asystole. Return of spontaneous circulation (ROSC) was achieved within four minutes of CPR and epinephrine administration. Endotracheal intubation was performed without sedative or paralytic agents and the patient was transported to the emergency department (ED). A prehospitalization 12-lead electrocardiogram (ECG) demonstrated diffuse anterolateral ST segment depression and aVR ST segment elevation (Image 1a). Upon arrival to

the ED, the patient was found to be pulseless with electrical activity and required an additional seven minutes of CPR and multiple doses of epinephrine before ROSC was achieved. Point-of-care ultrasound demonstrated depressed left ventricular function without signs of right ventricular strain, aortic enlargement, or apical ballooning syndrome. The patient had fixed and dilated pupils, no spontaneous respiratory efforts, no response to painful stimuli, and required continuous epinephrine to maintain his blood pressure.

Based on the prehospital ECG, a posterior ST segment elevation myocardial infarction was considered as a cause of his arrest, although a repeat ECG demonstrated substantial resolution of the prehospital electrocardiographic abnormalities (Image 1b).

The case was discussed with the critical care cardiologist, and the cardiac catheterization laboratory was activated. The absence of an initial shockable rhythm raised diagnostic uncertainty and a computed tomography (CT) of the head was obtained prior to catheterization. CT of the head demonstrated diffuse SAH with intraventricular extension and mild hydrocephalus. Follow-up CT angiogram revealed a small anterior communicating artery aneurysm. The plan for coronary angiography was cancelled. Soon after admission to

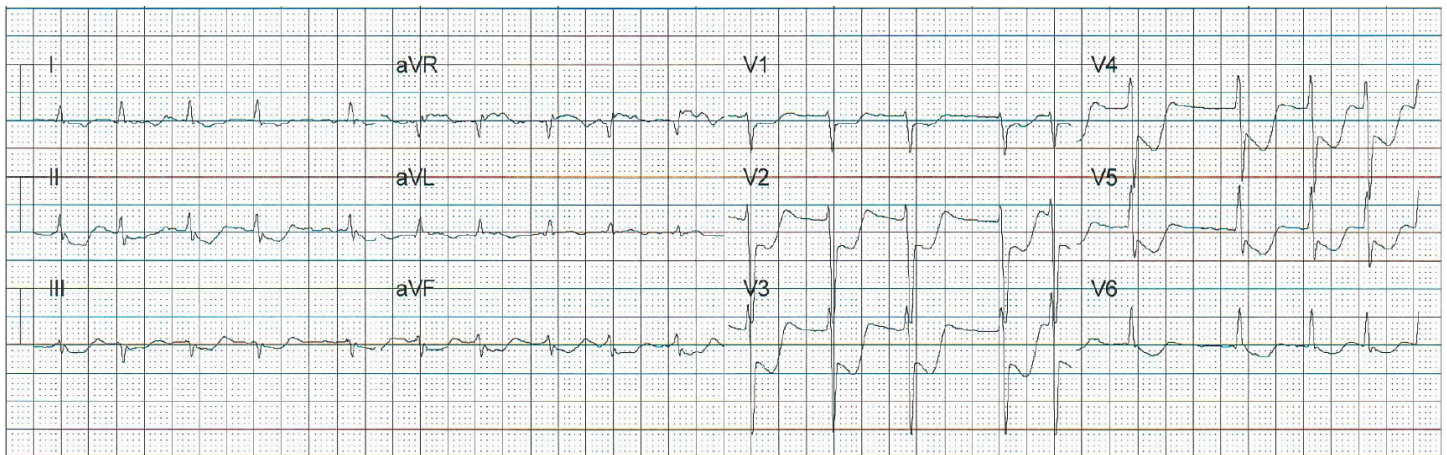

Image 1a. Post-resuscitation electrocardiogram on scene demonstrating atrial fibrillation with rapid ventricular rate of 114 bpm and diffuse ST depressions and ST elevation in aVR, in patient with cardiac arrest secondary to subarachnoid hemorrhage. *bpm*, beats per minute

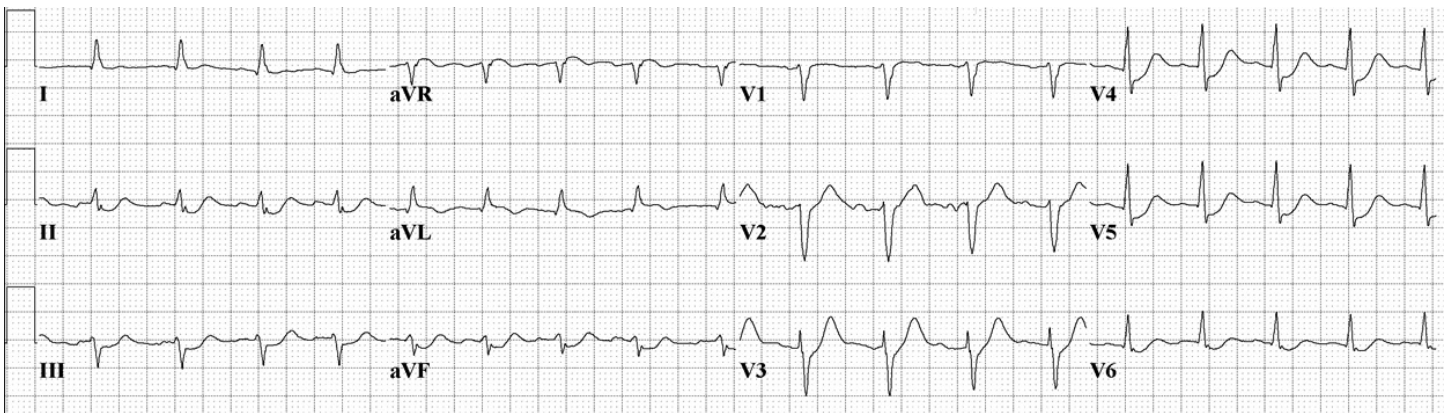

Image 1b. Electrocardiogram on admission showing normal sinus rhythm and substantial improvement in the prehospital electrocardiographic abnormalities.

the neurosciences intensive care unit the patient was declared brain dead and became an organ donor.

DISCUSSION

It is estimated that only 2-8%¹⁻³ of OHCA are caused by SAH. More than half of SAH-CA patients collapse without preceding headache and 12% may never reach medical attention.⁶⁻⁹ Non-cardiac causes of OHCA more often present with a non-shockable rhythm, like pulseless electrical activity (PEA) and asystole. Almost all patients with SAH have been shown to have ECG changes, and nearly two-thirds had changes suggestive of myocardial infarction or ischemia.¹⁰⁻¹⁴ ECG changes in the setting of SAH can include sinus tachycardia, atrial fibrillation, ST segment elevation or depression, QT prolongation, and rarely torsades de pointe, ventricular tachycardia and ventricular fibrillation (VF).^{10,11} VF after an initially non-shockable rhythm is likely secondary to CPR and epinephrine administration,¹⁴ VF and torsades de pointe in patients with OHCA secondary to SAH are uncommon.^{4,10,11,14}

Anoxic ischemic brain injury from primary cardiac causes of sudden cardiac arrest preferentially affect the cortex and diencephalon and spare the brainstem.¹⁵⁻¹⁷ Absent pupillary, corneal, oculocephalic responses, spontaneous breathing or a Full Outline of UnResponsiveness (FOUR) score of 0 is highly unusual after CPR and ROSC unless associated with extremely prolonged resuscitation or exsanguination.^{18,19} A FOUR score is a 20-point clinical grading scale (with scores of 0 to 16) designed to assess patients with an impaired level of consciousness.¹⁹ The FOUR score assesses eye responses, motor responses, brainstem reflexes, and breathing pattern. It can be used in place of the Glasgow Coma Scale in intubated patients with traumatic or nontraumatic brain injuries and has been validated in the ED.²⁰ The FOUR score would test several brainstem reflexes and breathing drive not identified with a GCS of 3.

Why does massive SAH lead to cardiac arrest? Why do patients with SAH-CA present with asystole or PEA? The cause of SAH-CA is not due to intrinsic cardiac disease, as

coronary angiography and autopsy data have frequently shown patients have normal coronary arteries.^{10,11} In contrast, focal ischemia causes regional electrophysiological abnormalities and triggered automaticity, resulting in VF.¹⁷ The proposed pathophysiologic mechanism for cardiac arrest secondary to SAH is summarized in Image 2. Mechanisms for SAH-CA include (1) massive catecholamine release and sympathetic surge leading to cardiac stunning, or (2) sudden massive intracranial pressure (ICP) increase leading to brainstem dysfunction with respiratory arrest and hypoxia.^{20,21} The latter theory is supported in that the frequency of stress cardiomyopathy has been shown to be comparable among SAH patients regardless of cardiac arrest.³

A massive ICP surge results in a loss of brainstem reflexes leading to respiratory arrest and anoxia. Severe hypoxia triggers a cascade of biochemical changes, eventually triggering an endogenous release of adenosine acting on the

heart to decrease contractility, atrioventricular conduction and pacemaker automaticity.¹² Profound bradycardia and cardiac arrest can also occur as a result of an intense Cushing reflex.

A non-shockable rhythm in the setting of sudden cardiac arrest should raise suspicion for a primary non-cardiac etiology despite ECG changes suggestive of myocardial infarction or ischemia. The absence of brainstem reflexes should heighten suspicion for an intracranial process and an emergent head CT should be performed, given that a substantial proportion of cardiac arrest patients with non-shockable rhythms who achieve ROSC are patients with SAH.^{3,5} We propose that “hemorrhage” be added to the “H’s and T’s” differential for PEA or asystolic arrests originally described in the resuscitation guidelines.¹⁷ Remember that cardiorespiratory support should be maintained for brain death determination and possible organ donation, as SAH-CA is associated with poor outcomes.^{1,21-23}

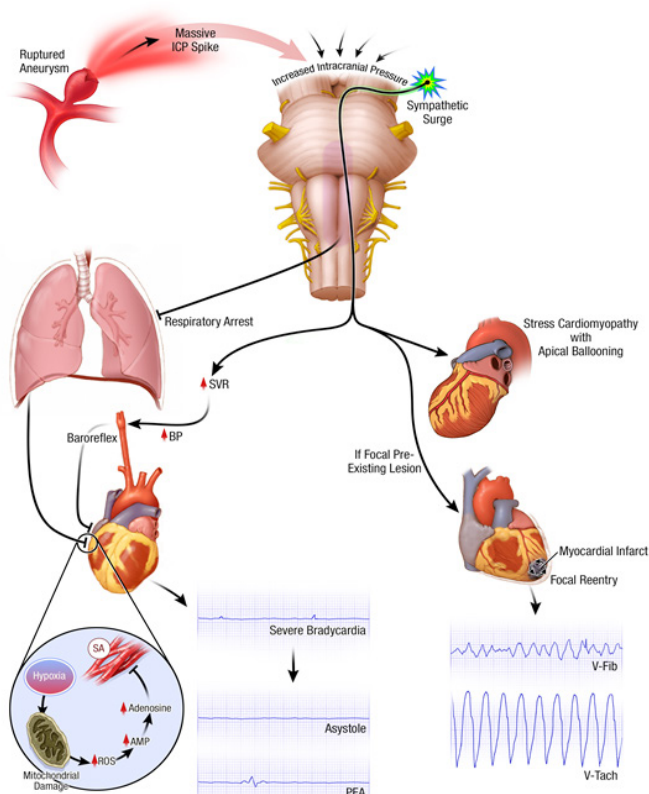

Image 2. Pathophysiologic mechanism of cardiac arrest secondary to subarachnoid hemorrhage. Massive catecholamine release and sympathetic surge may stun cardiac tissue and/or cause an intense Cushing reflex; hypertension and bradycardia. A sudden massive increase in intracranial pressure may cause brainstem dysfunction and respiratory arrest from hypoxia. Severe hypoxia may trigger a cascade of biochemical changes, ultimately triggering endogenous release of adenosine, which causes profound bradycardia. ICP, Intracranial pressure; ROS, reactive oxygen species; AMP, activated protein kinase; PEA, pulseless electrical activity; BP, blood pressure; SA, striated muscle

Address for Correspondence: Jessica Stanich, MD, Mayo Clinic, 200 First St. SW, Rochester, MN 55905. Email: Stanich.Jessica@mayo.edu.

Conflicts of Interest: By the CPC-EM article submission agreement, all authors are required to disclose all affiliations, funding sources and financial or management relationships that could be perceived as potential sources of bias. The authors disclosed none.

Copyright: © 2017 Zachariah et al. This is an open access article distributed in accordance with the terms of the Creative Commons Attribution (CC BY 4.0) License. See: <http://creativecommons.org/licenses/by/4.0/>

REFERENCES

1. Arnaout M, Mongardon N, Deye N, et al. Out-of-hospital cardiac arrest from brain cause: epidemiology, clinical features, and outcome in a multicenter cohort*. *Crit Care Med.* 2015;43(2):453-60.
2. Mitsuma W, Ito M, Kodama M, et al. Clinical and cardiac features of patients with subarachnoid haemorrhage presenting with out-of-hospital cardiac arrest. *Resuscitation.* 2011;82(10):1294-7.
3. Toussaint LG 3rd, Friedman JA, Wijdicks EF, et al. Survival of cardiac arrest after aneurysmal subarachnoid hemorrhage. *Neurosurgery.* 2005;57(1):25-31; discussion 25-31.
4. Davis TP, Alexander J, Lesch M. Electrocardiographic changes associated with acute cerebrovascular disease: a clinical review. *Prog Cardiovasc Dis.* 1993;36(3):245-60.
5. Di Pasquale G, Pinelli G, Andreoli A, et al. Holter detection of cardiac arrhythmias in intracranial subarachnoid hemorrhage. *Am J Cardiol.* 1987;59(6):596-600.
6. Inamasu J, Miyatake S, Tomioka H, et al. Subarachnoid haemorrhage as a cause of out-of-hospital cardiac arrest: a prospective computed

- tomography study. *Resuscitation*. 2009;80(9):977-80.
7. Shin J, Kim K, Lim YS, et al. Incidence and clinical features of intracranial hemorrhage causing out-of-hospital cardiac arrest: a multicenter retrospective study. *Am J Emerg Med*. 2016;34(12):2326-30.
 8. Kırkcıyan I, Meron G, Sterz F, et al. Spontaneous subarachnoid haemorrhage as a cause of out-of-hospital cardiac arrest. *Resuscitation*. 2001;51(1):27-32.9.
 9. Schievink WI, Wijdicks EF, Parisi JE, et al. Sudden death from aneurysmal subarachnoid hemorrhage. *Neurology*. 1995;45(5):871-4.
 10. Brouwers PJ, Wijdicks EF, Hasan D, et al. Serial electrocardiographic recording in aneurysmal subarachnoid hemorrhage. *Stroke*. 1989;20(9):1162-7.
 11. Randell T, Tanskanen P, Scheinin M, et al. QT dispersion after subarachnoid hemorrhage. *J Neurosurg Anesthesiol*. 1999;11(3):163-6.
 12. Park I, Kim YJ, Ahn S, et al. Subarachnoid hemorrhage mimicking ST-segment elevation myocardial infarction after return of spontaneous circulation. *Clin Exp Emerg Med*. 2015;2(4):260-3.
 13. Kuroiwa T, Morita H, Tanabe H, et al. Significance of ST segment elevation in electrocardiograms in patients with ruptured cerebral aneurysms. *Acta Neurochir (Wien)*. 1995;133(3-4):141-6.
 14. Straznitskas AD, Wong S, Kupchik N, et al. Secondary ventricular fibrillation or pulseless ventricular tachycardia during cardiac arrest and epinephrine dosing. *Am J Crit Care*. 2015;24(3):e22-7.
 15. Ornato JCCRIRCEC, Principles and Practice. Humana Press; 2005. Pg 529.
 16. Schmidt JM, Crimmins M, Lantigua H, et al. Prolonged elevated heart rate is a risk factor for adverse cardiac events and poor outcome after subarachnoid hemorrhage. *Neurocrit Care*. 2014;20(3):390-8.
 17. Luqman N, Sung RJ, Wang CL, et al. Myocardial ischemia and ventricular fibrillation: pathophysiology and clinical implications. *Int J Cardiol*. 2007;119(3):283-90.
 18. Wijdicks EF, Bamlet WR, Maramattom BV, et al. Validation of a new coma scale: The FOUR score. *Ann Neurol*. 2005;58(4):585-93.
 19. Kornbluth J and Bhardwaj A. Evaluation of coma: a critical appraisal of popular scoring systems. *Neurocrit Care*. 2011;14(1):134-43.
 20. Stead LG, Wijdicks EF, Bhagra A, et al. Validation of a new coma scale, the FOUR score, in the emergency department. *Neurocrit Care*. 2009;10(1):50-4.
 21. Khanal K, Bhandari SS, Shrestha N, et al. Comparison of outcome predictions by the Glasgow coma scale and the Full Outline of UnResponsiveness score in the neurological and neurosurgical patients in the Intensive Care Unit. *IJCCM*. 2016;20(8):473-6.
 22. Fukuda T, Ohashi-Fukuda N, Kondo Y, et al. Epidemiology, risk factors, and outcomes of out-of-hospital cardiac arrest caused by stroke: a population-based study. *Medicine (Baltimore)*. 2016; 95(14):e3107.
 23. Inamasu J, Saito R, Nakamura Y, et al. Survival of a subarachnoid hemorrhage patient who presented with prehospital cardiopulmonary arrest: case report and review of the literature. *Resuscitation*. 2001;51(2):207-11.