UC Irvine

Clinical Practice and Cases in Emergency Medicine

Title

Rare External Jugular Vein Pseudoaneurysm

Permalink

https://escholarship.org/uc/item/8z02x1nw

Journal

Clinical Practice and Cases in Emergency Medicine, 4(2)

Authors

Wallace, Patrick J. Haber, Jordana

Publication Date

2020

DOI

10.5811/cpcem.2019.12.45076

Copyright Information

Copyright 2020 by the author(s). This work is made available under the terms of a Creative Commons Attribution License, available at https://creativecommons.org/licenses/by/4.0/

Peer reviewed

CASE REPORT

Rare External Jugular Vein Pseudoaneurysm

Patrick J. Wallace, DO, MS Jordana Haber, MD

University of Nevada Las Vegas, Department of Emergency Medicine, Las Vegas, Nevada

Section Editor: Rick A. McPheeters, DO

Submission history: Submitted September 4, 2019; Revision received December 20, 2019; Accepted December 18, 2019

Electronically published March 2, 2020

Full text available through open access at http://escholarship.org/uc/uciem_cpcem

DOI: 10.5811/cpcem.2019.12.45076

External jugular vein pseudoaneurysm is a very rare cause of a neck mass due to the low pressure venous system. This case demonstrates a 27-year-old female who presented to the emergency department with a non-tender, compressible, left-sided neck mass that enlarged with valsalva and talking, and intermittent paresthesias. Upon workup, she was diagnosed with an external jugular vein pseudoaneurysm. Complications of this diagnosis are mentioned in the literature; however, most patients with an external jugular vein pseudoaneurysm or aneurysm can be safely discharged with close follow-up with a vascular surgeon. [Clin Pract Cases Emerg Med. 2020;4(2):214–218.]

INTRODUCTION

Venous aneurysms are very rare compared to arterial aneurysms.¹⁻⁷ This is postulated to be related to the low pressure system in the superior vena cava.^{2,3,6,8} Because of this 77% of venous aneurysms are located in lower extremities.⁷ In addition, pseudoaneurysms of the external jugular vein are less common than aneurysms of the internal jugular vein, making them an exceedingly rare entity.^{3,5,7}

An aneurysm is defined as a dilation of all three layers of the vein wall. The histology of an aneurysm may show thinning of the elastic fiber wall, decreased smooth muscle in the media, and replacement of smooth muscle by fibrous tissue, ^{7,9,10} whereas pseudoaneurysm is a tear through the outer layers of venous wall, the tunica adventitia and tunica media. The histology of a pseudoaneurysm shows collection of blood and thrombus in the wall.

CASE REPORT

An otherwise healthy 27-year-old African-American female presented to the emergency department complaining of a left neck mass with associated paresthesias radiating up her left lateral neck and down the left arm. These paresthesias were intermittent and positional. She noticed the mass present suddenly about two months prior to presentation and endorsed gradual increase in size, in addition to intermittent and positional paresthesias. The mass was painless and enlarged with talking and valsalva maneuvers. She denied any recent interventions including

massage, chiropractics, or neck manipulation. She had no known personal or family history of connective tissue disease. The patient also denied social history including smoking, alcohol, or substance use. However, she had been in a motor vehicle accident about four months prior without any significant injuries or immediate complications. This was a low-speed crash and the patient was able to self-extricate and self-ambulate without assistance immediately after the injury. No medical evaluation or imaging was completed at that time.

On physical exam, she had a 2-centimeter (cm) soft, compressible, non-pulsatile, nontender mass that enlarged with valsalva and talking along the antero-lateral left neck (Image 1). The mass was soft and mobile. It did not move or change in size with respirations or swallowing. There was no overlying erythema, warmth, ecchymosis, induration, or surrounding lymphadenopathy. Strength and sensation were intact in all extremities. Adson's, Allen's, and Roo's tests were all normal. Her paresthesias were not exacerbated with movement of her neck or arm, compression or distraction of the neck, or with Spurling's maneuver. Her neck was non-tender without restriction of motion, hypertonicity of muscles, or edema.

Basic blood work showed no abnormal findings. Computed tomography (CT) of the neck with contrast showed a 1.7 cm x 1.4 cm x 2 cm pseudoaneurysm of the left external jugular vein (Images 2 and 3). The case was discussed with the vascular surgeon on call. The patient had

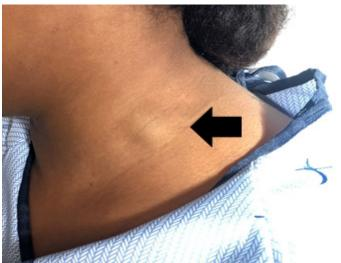

Image 1. Two-centimeter left external jugular pseudoaneurysm as seen on physical exam.

no signs that the pseudoaneurysm was expanding, causing airway compromise, had active extravasation, or was causing emergent neurological involvement at that time. We agreed she was safe for discharge at that time and could follow up with vascular surgery as an outpatient.

DISCUSSION

We found minimal literature on the topic of external jugular vein aneurysm and pseudoaneurysm, with only two other case reports of pseudoaneurysm published. We could not find any articles that had performed a formal review of the

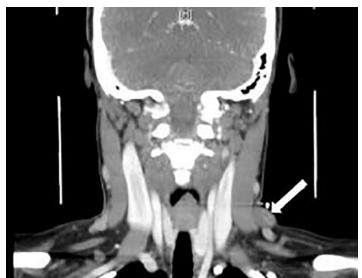

Image 2. Computed tomography with contrast coronal view of left external jugular venous pseudoaneurysm (arrow).

CPC-EM Capsule

What do we already know about this clinical entity?

External jugular venous pseudoaneurysm is a rare presentation. It is rarely symptomatic and often caused by trauma or cannulation of the internal jugular vein.

What makes this presentation of disease reportable?

Although ultrasound or computed tomography (CT) with angiography is recommended, in this case we demonstrate CT with contrast is sufficient to make the diagnosis.

What is the major learning point? Ultrasound is the standard of care imaging modality. If asymptomatic, most pseudoaneurysms can be safely discharged and follow up with vascular surgery as an outpatient.

How might this improve emergency medicine practice?

Complications are very rare and often not lifethreatening and can be managed as an outpatient.

literature. The table below compares the case reports available in this field of research.

The most common presentation for aneurysm and pseudoaneurysm is a pulsatile, palpable mass that enlarges with valsalva. ^{1,10} Other symptoms include pain, dysphagia, hoarseness, and neurological findings. ^{1,6} Doppler ultrasound is the gold standard and recommended first imaging technique for aneurysms and pseudoaneurysms. ^{5,11}

Ultrasound can show turbulent flow and dilation with 95% accuracy for pseudoaneurysm.¹ It is non-invasive and helps differentiate vascular from non-vascular causes. Arterial pseudoaneurysms are seen as pulsatile and turbulent waveform on Doppler ultrasound.⁴ (CT angiography, magnetic resonance imaging, and magnetic resonance venography can more accurately demonstrate size and extent, but are not first line.^{5,6,8,11,12} Additionally, CT with intravenous contrast may be a suitable imaging modality in cases where ultrasound or clinical uncertainty requires a CT without angiography. To our knowledge this is the only case in the literature where an external jugular vein pseudoaneurysm was diagnosed with a contrast CT without angiography.

Table. Comparison list of articles on the topic of aneurysm and pseudoaneurysm of the external jugular vein.

- de la companya de l		.d	o or arrical your arra po	cadodilodi yolil ol tik	्र दर्भाता विश्ववादा र	:		
				Symptomatic (excluding				
Author, date	Age	Location	Type	swelling)	Intervention	Complications	Size	Medical History
Ekim et al. 2002 ⁹	21 M	External Jugular	Aneurysm	No	Surgical	None	2.0 cm diameter	None
Mohanty et al. 2013 ¹¹	12 M	External Jugular	Aneurysm	o _N	Surgical	None	$3.4 \times 3.3 \times 3.0$ cm	None
Lucatelli et al. 2017¹⁵	56 F	External Jugular	Aneurysm	No N	Surgical	None	3.0 × 3.0 cm	Hypertension, mixed connective tissue disease
Lee et al. 2006 ⁷	63 F	External Jugular	Aneurysm	o _N	None	None	2.8 cm diameter	None
Kirmani et al. 2011 ⁸	35 M	External Jugular	Aneurysm	o N	None	None	$3.0 \times 1.5 \text{ cm}$	None
Karapolat et al. 2004 ⁶	4 ∑	External Jugular	Aneurysm	o N	Surgical	None	1) 1.0 x 1.0 cm; 2) 2.0 x 1.0 cm	none
Grigorescu et al. 2012 ⁵	58 F	External Jugular	Pseudoaneurysm	Yes. Cervical constriction, pulsatile burning sensation	Avoid excessive physical exertion	None	3.5 × 3.0 cm	Hypertension, atrial fibrillation, mitral and aortic regurgitation, pulmonary hypertension
Drakonaki et al. 2011 ⁴	74 F	External Jugular	Aneurysm	No	None	None	2.2 cm	Internal jugular vein catheterization 2 years prior
Chapman et al. 2018³	75 F	External Jugular	Aneurysm	o N	Surgical	None	"Ping pong-ball size"	Hypertension
Basbug et al. 2015²	19 F	External Jugular	Aneurysm	ON	Surgical	None	2.5 x 3.5 x 1.5 cm	Lipoma excision Right supraclavicular region 11 years prior
Regina et al. 1992¹⁴	39 F	External Jugular	Aneurysm	o N	Surgical	None	4.0 cm	None
Shah et al. 2015¹²	25 M	External Jugular	Pseudoaneurysm	O _N	Surgical	None; of note hemorrhage and thrombosis were present on histology	7.0 × 6.0 cm	None
Swaika et al. 2013 ¹³	∑ ∞	External Jugular	Aneurysm	o _N	Surgical	None	2.0 x 1.0 cm	None

M, male; F, female; cm, centimeter.

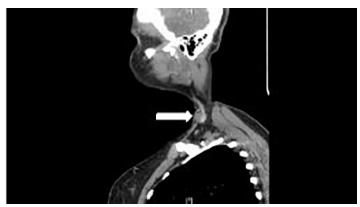

Image 3. Computed tomography with contrast sagittal view of left external jugular venous pseudoaneurysm (arrow).

Venous aneurysms are classified as primary (congenital) and secondary (acquired).^{2,5,8} Causes of primary venous aneurysms are not fully understood,^{9,13} while possible etiologies for secondary aneurysms within the venous system include thoracic outlet obstruction, trauma, chronic inflammation, degeneration, and increased venous pressure.^{2,4,5,11,14} Known risk factors for secondary venous aneurysms include recent trauma, cardiovascular disease, and age.³

Pseudoaneurysms in the arterial system of the neck have similar underlying etiology to include trauma, ^{1,3} venous valve insufficiency,³ tumor,³ and iatrogenic causes such as surgical interventions or central line complications. ¹ There are currently only two other case reports on external jugular vein pseudoaneurysm. ^{5,12} Shah et al discusses one of these case reports, specifically a fusiform dilation. This patient had no past medical history and no evidence of trauma other than repeated irritation to the neck by the sling and buckle of his rifle. ¹²

Venous aneurysms and pseudoaneurysms are a rare cause of neck masses. 4,15 The differential diagnosis includes lymphocele, cavernous hemangioma, hygroma, abscess, cyst, laryngocele, lymph node, tumor, thyroglossal cyst, and branchial cleft cyst. 4,5,12,15 Enlargement of the mass with valsalva or excursion is suspicious for laryngocele, aneurysm, or pseudoaneurysm. 8,10

Complications may include pulmonary embolism, thrombus formation or thrombophlebitis, and rupture. 5,6,8,10,12 The research suggests there is risk of major embolic complications from jugular vein aneurysms. However, McCready et al states: "Based on the few cases in the literature, rupture or thromboembolic complications in patients with axillary or subclavian venous aneurysms do not appear to occur. Conservative therapy is appropriate for patients with axillary and subclavian venous aneurysms." At the time of this publication there were no reports in the literature of any of the above-mentioned complications from external jugular vein pseudoaneurysm. These complications are mostly seen in the lower extremities from popliteal and femoral aneurysms. 7,10,14

Surgical indications include large aneurysms compressing nearby structures, potential for thrombus, cosmetic reasons, or presence of symptoms. 7,10 Venous aneurysms of the neck are often asymptomatic requiring no intervention and can be monitored. 1,2,5 Approximately 89% of iatrogenic pseudoaneurysms will heal spontaneously without intervention. Upon our review, the case reports where patients underwent surgery were all for cosmetic reasons. Management can include supportive care and outpatient follow-up with surgery. Symptomatic patients may need to be admitted for observation if there are concerns for rapidly enlarging pseudoaneurysm, rupture, or signs of hemodynamic instability. As noted in the table below, none of the patients discussed in these case reports had concerning symptoms that would warrant admission and we believe the majority of patients with jugular vein pseudoaneurysms can be safely discharged and follow-up with a vascular surgeon.

CONCLUSION

Pseudoaneurysms of the external jugular vein are very rare with only two other case reports published in the literature. Pseudoaneurysm presents as a pulseless mass that enlarges with valsalva and exertion. No complications have been reported in the literature and no intervention is indicated in the asymptomatic patient. If asymptomatic, patients can be safely discharged with outpatient referral to surgery for cosmetic excision.

Documented patient informed consent and/or Institutional Review Board approval has been obtained and filed for publication of this case report.

Address for Correspondence: Patrick J. Wallace, MS, DO, University of Nevada Las Vegas, Department of Emergency Medicine, 901 Rancho Ln, Ste 135, Las Vegas, NV 89106. Email: Patrick.wallace@unlv.edu.

Conflicts of Interest: By the CPC-EM article submission agreement, all authors are required to disclose all affiliations, funding sources and financial or management relationships that could be perceived as potential sources of bias. The authors disclosed none.

Copyright: © 2020 Wallace et al. This is an open access article distributed in accordance with the terms of the Creative Commons Attribution (CC BY 4.0) License. See: http://creativecommons.org/licenses/by/4.0/

REFERENCES

 Abdel-Aty Y and Bellew M. Endovascular management of a refractory pseudoaneurysm of the sternocleidomastoid artery caused by attempted internal jugular central line placement with long

- term follow-up: a case report and review. *Case Rep Otolaryngol.* 2018;2018:8324908.
- Basbug HS, Bitargil M, Karakurt A, et al. External jugular vein aneurysm in a young woman: An uncommon cause of neck mass. *Int* J Cardiovasc Acad. 2016;2(1):16-18.
- Chapman DR, Ho RE, Gangemi A. A case report of a rare, spontaneous external jugular vein aneurysm. *Int J Surg Case Rep.* 2018;52:8-10.
- Drakonaki EE, Symvoulakis EK, Fachouridi A, et al. External jugular vein aneurysm presenting as a cervical mass. *Int J Otolaryngol*. 2011;2011:485293.
- Grigorescu I, Dumitrascu DL, Manole S, et al. Pseudoaneurysm of the external jugular vein communicating with the internal jugular vein. case report. *Med Ultrason*. 2012;14(3)257-60.
- 6. Karapolat S, Erkut B, Unlu Y. Multiple aneurysms of the left external jugular vein. *Turk J Med Sci.* 2005;35:43-45.
- Lee HY, Lee W, Cho YK, et al. Superficial venous aneurysm. Reports of 3 cases and literature review. J Ultrasound Med. 2006;25(6):771-6.

- 8. Kirmani S, Rashid M, Ali I, et al. External jugular vein aneurysm: a rare cause of neck swelling. *J Ultrasound Med*. 2011;30(8):1156-66.
- 9. Ekim H and Ozen S. Primary venous aneurysm of the external jugular vein. *East J Med.* 2002;7(1):24-5.
- McCready RA, Bryant MA, Divelbiss JL, et al. Subclavian venous aneurysm: case report and review of the literature. *J Vasc Surg*. 2007;45(5):1080-2.
- 11. Mohanty D, Jain BK, Garg PK, et al. External jugular vein aneurysm: case report. *J Nat Sci Biol Med*. 2013;4(1):223-5.
- 12. Shah NM, Shah VS, Dalai PR, et al. A pseudoaneurysm of the external jugular vein a case report. *BMJ*. 2015;7(2)52-4.
- 13. Swaika S, Basu S, Bhadra RC, et al. Multiple venous aneurysms of neck. *J Indian Assoc Pediatr Surg*. 2013;18(1):25-6.
- 14. Regina G, Cardia G, Squeo MA, et al. Aneurysm of the internal jugular vein—a case report. *Vasc Surg.* 1988;22(3):169-71.
- Lucatelli P, Tommasino G, Guaccio G, et al. External jugular vein spontaneous aneurysm, diagnosis, and treatment with video. Ann Vasc Surg. 2017;41:282.e11-282.e13.